Histological Effects of Aqueous Extract of Moringa oleifera on the Liver Tissues of Wistar rats fed with High Fat Diet

ABSTRACT

Moringa oleifera belongs to family of moringaceae and is considered as one of the world's most useful trees, as almost every part of the plant can be used for either as food, or therapeutic purposes. Fatty diet is a significant factor in the pathogenesis of non-alcoholic fatty Liver disease (NAFLD). The study was designed to examine histological effects of aqueous extract of Moringa oleifera on the liver tissues of wistar rat fed with high fat diet. Twenty five adult rats were divided into five groups of five animals each .While group A received distilled water daily only, groups Band C received aqueous extract of Moringa oleifera at doses of 200 mg/kg body weight and fat high diet (30% w/w of the total mash feed) respectively for a duration of seventy days. Others (groups D and E) received aqueous extract of Moringa oleifera at doses of 200 mg/kg body weight and fat high diet for a duration of seventy days. Histology of the liver of the rats fed with high fat diet exhibited significant changes in the architecture of liver tissue. The changes include micro and macro vascular steatosis, increased fatty infiltration, inflammation, sinusoidal dilation, degeneration of veins and vacuolization as compared to normal liver histology. Treatment with 200 mg/kg extract of Moringa oleifera significantly attenuated these effects imposed by high fat diet as compared to the control group. Therefore demonstrated that daily administration of Moringa oleifera leaves extract to rats for a period of 70 days may reverse the formation of hepatic steatosis in non-alcoholic fatty liver disease.

Keywords; Vascular steatosis, non-alcoholic fatty liver disease, Moringa oleifera Obayuwana E¹ Ubhenin A. E² Innih, S. O¹ Iwee R¹ Eidaghese E.C¹

¹Department of Anatomy, School of Basic Medical sciences, College of Medical sciences, University of Benin, Benin City, Nigeria.

²Department of Biochemistry, Faculty of Basic Health science, Federal University Lafia, Nasarawa, Nigeria.

²corresponding author email:

ehibram@yahoo.co.uk

Access this article online

Quick Response Code



Website http://ijfmi.com/

INTRODUCTION

Moringa oleifera belongs to family of moringaceae and macrophage polarization may be the underlining is commonly called ben oil or drumstick tree. The tree is widely cultivated in Africa, Central and South America, Sri Lanka, India, Malaysia and the Philippines. In Nigeria it is mostly grown in the northern and South-West parts. Moringa oleiferais considered one of the world's most useful trees, as almost every part of the tree can be used for either as food, or therapeutic purposes .^{1,2,3} The leaves can be eaten fresh cooked or stored as dried powder for several months ,the pods when young can be cooked, eaten like beans.⁴ Its oil, leaf extract and micronutrients have been reported to contain antimicrobial, anti- inflammatory, antioxidant, antihypotensive, anti-asthmatic, antispasmodic and antidiabetic .5, 6,7,8,Other acclaimed medical uses include regulation thyroid status, maintenance of cholesterol levels, anti- tumor, antifertility and antiulcer. 9,10,11. The risk factors such as overweight, visceral adiposity, adipocytokines may increase the flow of free fatty acids (FFAs) to the liver. Other are alterations of intestinal microbial and increased permeation of bacterial endotoxins from the gut which may activate Toll-like receptor signaling cascades and lead to polarization of macrophages. All these events which may include increased FFAs, cytokines from endotoxins, insulin adipocytes, resistance.

MATERIALS AND METHODS

Plant Collection and Identification

Moringa oleifera leaves were harvested from area around Owan east local government area of Edo state, Benin City. They were identified in the Department of plant biology and biotechnology, faculty of life sciences, University of Benin. The leaves were dried in a shaded room for one week and grinded to powdered form using mortar and pestle (mechanical form).

The powdered extract was put in a dried container and was kept in a cool dry place.

Preparation of Plant Extract

The powdered extract was soaked in distilled water for forty-eight hours at room temperature. The mixture was filtered using a Buchner funnel and Whatman No.1 filter paper. Dried aqueous extracts were obtained after removing the solvent by evaporation under reduced pressure using Rotary evaporator¹⁸. The extract was stored in an air-tight container and kept in the refrigerator at 4°C until use

Experimental Animals

Twenty-four (25) Adult Wistar rats of both sexes, weighing 150-300 g were randomly separated into four periods of seventy days (ten weeks).

mechanism of pathogenesis of NAFLD.¹²The initial stage of NAFLD is liver steatosis characterized by the accumulation of triglycerides as macro- and/or micro vesicular lipid vacuoles in some liver cells.13 The elevated level of triglycerides in the liver cells arises from imbalance between triglyceride biosynthesis and catabolism, which is due to the result of very high caloric and/or unbalanced diet. An increased de novo synthesis of triglycerides or increased lipolysis in adipose tissue can also account for this imbalance. Excess intake of high fat diet has been implicated in hyperlipidemia, which has been one of the major causes of cardiovascular disease, metabolic syndrome, obesity which presents in fatty liver disease. ¹⁴Alimentary factors, in particular, saturated fats and cholesterol can significantly alter the liver metabolic processes, affect lipid metabolism, biosynthesis of the fatty acids and the lipoprotein formation.^{15,16} The degree of saturation of these fatty acids contributes to the development of many diseases such as atherosclerosis, diabetes and steatohepatitis .17 Intake of high fat diet for a prolong period of time has been the major cause of metabolic syndromes¹⁷. Therefore, the study was designed to examine histological effects of aqueous extract of Moringa oleifera on the liver of wistar fed with high diet. rat fat

(4) groups; Control, A, B, & C, of six rats each. The rats were procured from the Animal House, Department of Pharmacology, University of Benin, Benin City. The rats were allowed two weeks to acclimatize to Anatomy Departmental Animal House, where they were housed in standard animal cages. They were allowed free access to drinking water and standard livestock feed (vital grower's feed, livestock feed company, Benin City).All animals were treated in accordance with the Guide for the care and use of laboratory Animals prepared by the National Academy of Sciences and Published by the National Institute of Health Guide for the use of Laboratory Animal (NIN, 2002 Production, No. 83-23), Revised 1978 and also according to our previous published article.¹⁹

Preparation of High Fat Diet

A mixture containing 50%w/w of egg yolk (boiled) and saturated fat were mixed with in mash feed (growers mash (30%w/w) to give high fat diet. The resulting mash containing (30%w/w) egg yolk saturated fat mixture and 70% mash feed were then fed to rats for a

Experimental Design

The design consisted of 25 rats, divided in five groups Method of Sacrifice and Tissue Collection of five rats each.

Group A: (Control) received 1ml distilled daily.

Group B: Treated with 200mg/kg of the aqueous extract Moringa oleifera only.

Group C: fed with high fat diet only.

Group D: fed with high fat diet and 200 mg/kg of the aqueous extract Moringa oleifera simultaneously.

Group E: fed with high fat diet for ten weeks and thereafter treated 200 mg/kg of the aqueous extract Moringa oleifera.

aqueous leaf extract of Moringa oleiferawas done using hematoxylin, eosin and also Sudan black B.²⁰

orogastic tube for seventy consecutive days (10weeks).

At the end of the experiment, the animals were sacrificed under chloroform anesthesia. They were dissected and the liver tissues were excised, weighed and placed in specimen bottles containing buffered formalin for fixation.

Histopathological analysis

The liver were examined grossly in all the dissected rats. The portions of the liver was immediately fixed in 10% neutral formalin for a period of 24 hours, dehydrated in several grades (70-100%) alcohol embedded in paraffin (58-60°C) and sectioned at 5 μ m To ensure accuracy of treatment, administration of the thickness . The sections were stained with

Photomicrography:

The figures below show photomicrographs representing the histological results of the processed tissues.

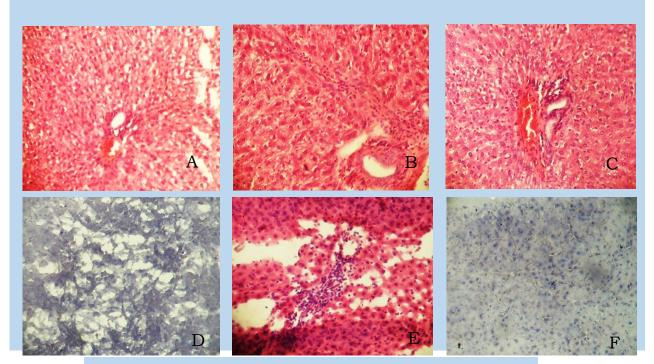

| Obayuwana et al; Histological Effects of Aqueous Extra | act of Moringa oleifera on the Liver Tissues | s of Wistar rats fed with High Fat Diet |
|--|--|---|
| | | - |
| | ÷ - | - |

FIGURES: A: Control: Rat liver composed of hepatocytes, sinusoids, central vein and bile duct (H&E x 100),
B: Rat liver given Moringa only showing mild periportal lymphocytosis A (H&E x 100), C: Rat liver given high fat diet only showing focal intimal erosion and mild periportal lymphocytosis (H&E x 400), D: Rat liver given high fat diet showing macrovesicular steasis (positive for sudan black B) (S.B x 100), E: Rat liver given fat and Moringa simultaneously showing unremarkable hepatocytes and moderate periportal lymphocytosis (H&E x 100), F: Rat liver given fat and Moringa oleifera simultaneously showing negative sudan black Hepatocytes (S.B x 100), G: rat liver given high fat diet, then Moringa, showing focal perinuclear fat vacuolation (H&E x 400), H: Rat liver given high fat diet, then moringa oleifera showing hepatocytes negative for sudan black B.A (S.B

x400).

RESULTS AND DISCUSSION

.

Histopathological examination is one of methods used evaluate the effect of medicinal plants on experimental induced steatosis in rats .Nonalcoholic fatty liver disease (NAFLD) is a common health problems characterized by high lipid accumulation in the hepatocytes of the liver parenchyma. The pathological manifestation mimic to that of alcoholinduced liver injury in human, but it occurs in individuals without a significant history of alcohol ingestion. NAFLD comprises a wide spectrum of liver damage, ranging from simple macrovesicular steatosis to steatohepatitis, advanced fibrosis, and cirrhosis.^{20,21} Fatty liver is classified as either macrovesicular or microvesicular steatosis according to the size of the lipid vacuoles.

The most common form is macrovesicular steatosis and is generally the more severe disease though is often reversible^{20,21}. Macrovesicular steatosis are more

abundant than microvesicular as was observed above. The findings is in consonant with that of human and animal forms of non-

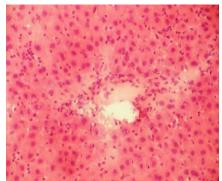

fatty liver disease NAFLD alcoholic which is characterized by a mixed macro and microvesicular type of hepatic steatosis ²²⁻²⁸. The histology of the liver tissue of rats fed with high fat diet exhibited significant alteration in the architecture of the liver tissue. The alteration include micro and macro vascular steatosis, increased fatty infiltration, inflammation, sinusoidal dilation, degeneration of veins and vacuolization as compared to normal liver histology in figure A,C. Treatment with the extract at dose of 200 mg/kg significantly attenuated these effects imposed by high fat diet as compared to high fat diet control figure B,D and E.

These damages were as result of up-regulation of the key genes responsible for lipid biosynthesis in the liver and also the down-regulation of the gene for fatty acid oxidation^{29,30}. The effect of *Moringa oleifera* in attenuating these damages is possibly due to up-

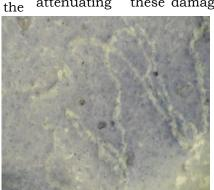

regulation of gene for fatty acid oxidation and or the down-regulation of hepatic biosynthetic genes^{31,32}. The mechanism of action of the extract might also due to free radical scavenging effect which primarilv is attributed to some

Int. J of Forensic Med Invest | May - Oct 2016 | Vol. 2 | No. 2 | ISSN: 2489-0278

present phytochemicals in the extract. The development of the histopathological changes in the groups fed with high fat diet can be explained in terms of the fact that some metabolites from lipid biosynthetic pathways are suitable precursor for many pathological processes especially inflammation and proliferation.33,34

Therefore, this extract seems to reverse fatty liver disease in the groups fed with high fat diet. This **COMPETING INTERESTS**

The author's affirm that there is no competing interests.

CONTRIBUTION OF AUTHORS

The authors declare that this work was done by the author's affirmed in this article and all liabilities to 9. claims relating to the content of this article.

ACKNOWLEDGEMENT

The authors are thankful to the Dr G.I Eze and other 10. ShuklaS, Matur R and PrakashAO. Antifertility Staff of Department of Anatomy, School of Basic Medical sciences, College of Medical sciences. University of Benin, Benin City, Nigeria for their 11. Gilani AH, Aftab K and Shaheen F. Antispasmodic technical assistance.

Obayuwana et al: Histological Effects of Aqueous Extract of Moringa oleifera o Masdovor Ni (cots) of EWISI Runfed 1992;60 F68126. REFERENCES

1. Oliveira JTA, SilveiraSB, Vasconcelos IM, Cavada BS and MoreiraRA. Compositional and nutritional attributes of seedsfrom the multipurpose tree Res. 1994a;8: 87-91. Obayuwana et alter Histological Effects of Aqueore Extract of Morines or Adamoi A, abider Assged of Wis Recensife contectives fat from -

1999;79:815-820.

- 2. D'souza J and Kulkarni AR. Comparative studies on nutritivevalues of tender foliage of seedlings and mature plants of Moringa oleifera Lam. J Econ Taxon Bot.1993;17: 479-485.
- 3. Anwar F, Ashraf MandBhanger MI. Interprovenance variationin the composition of Moringa oleifera oilseeds fromPakistan. J Am Oil Chem Soc.2005;82:45-51.
- 4. Agarwal B and MehtaA. Antiasthmatic activity of Moringa oleifera lam: A clinical study. Indian Journal of pharmacology.2008;40(1):28-31.
- 5. Caceres A, Cabrera O, Morales O, Mollinedo P andMendia P.Pharmacological properties of Moringa oleifera. 1: Preliminaryscreening for antimicrobial activity. J Ethnopharmacol. 1991;33:213-216.
- 6. Caceres A, SaraviaA, Rizzo S, Zabala L, Leon ED and Nave F. Pharmacologic properties of Moringa oleifera: 2: Screening forantispasmodic, antiinflammatory and diuretic activity. J Ethnopharmacol. 1992;36:233-237.

agrees well with the finding that medicinal plants as well as some food supplements ameliorated or reversed hepatic steatosis in animal models or patients with non-alcoholic fatty liver disease .35-38

Therefore we demonstrated that daily administration of Moringa oleiferaleaves extract to rats for a period of 70 days may reverse the formation of hepatic steatosis in non-alcoholic fatty liver disease.

- 7. Dangi SY, Jolly ClandNarayana S. Antihypertensive activityof the total alkaloids from the leaves of Moringa oleifera.Pharm Biol.2002;40:144-148.
- 8. .Guevara AP, Vargas C, and Sakurai H. An antitumorpromoter from Moringa oleifera Lam Mutat Res. 1999;440: 181-188.29.
 - HukkeriVI. NagathanCV, KaradiRV andPatilSV.Antipyretic and wound healing activities of moringa oleifera lam in rats. Indian J. Pharm. Sci. 2006;68 (1):124-126.
- profile of the aqueous extract of Moringa oleifera roots. J. Ethanopharmacol. 1988;22(1):51-62.

activity of active principle from Moringa oleifera. In Natural Drugsand the Digestive Tract, Capasso F,

- 12. .Gilani AH, Aftab K and Suria A.Pharmacological studieson hypotensive and spasmodic activities of pure compoundsfrom Moringa oleifera. Phytother Res. 1994a;8: 87-91.
 - alcholic fatty liverdisease. Diabet Med, 2005; 22:1129-33.
- 14. Clark JM, Brancati FL, and Diehl AM. Nonalcoholic fatty liverdisease. Gasterol, 2002; 122:1645-1657.
- 15. Mehta K, Van Thiel D H, Shah N, and v Mobarhan S. Nonalcholicfatty liver disease; Pathogenesis and the role of antioxidants. Nutr Rev.2002; 60:289-93.
- 16. .Younossi ZM. Review article: Current management of nonalcoholicfatty liver disease and non-alcoholic steatohepatitis. AlimentPharmacol Ther, 2008: 28:2-12.
- 17. .Ramgopal M, Attilalla IH, Avinash P, and Balaji M. Evaluation ofantilipidemic and antiobesity effeciency of Bauhinia purpurea bark extracton rats fed with high fat diet. Acad. J Plant Sci, 2010; 3:104-107.
- 18. Handa SS, Khanuja SPS, Longoand G, Rakesh DD. Extraction Technologies for medicinal and Aromatic Plants Italy:United Nation Industrial Development Organism and the International Centre for Science and High Technology.2008 (1stedn), no.66.
- 19. Ubhenin AEand Innih SO.Cardioprotective and Hypercholesterolemic effects of Ethanolic Extract of



Mormodical chanratia in Isoproterenol -Induced 29. Gudbrandsen OA, Rost TH, and Berge RK. Causes Myocardial Infarction in Adult Rats. Arch. Bas.App. and prevention of tamoxifen-induced accumulation Martur and the second state of Aqueous Extract of Moringa ologieration of the second state of Wight and the second state of th

- 20. Sharma V N, Garg and Paul 2006;**47**(10):2223-32. A. Antihyperglycemic, antihyperlipidemic antioxidative potential of Prosopis cineraria bark.Ind J Clin Biochem, 2010; 25:193-200.
- 21. Drury, R, A. B. and Wallington, E. A. Carleton's 31. Musso G, Gambino R, and Cassader M. Nonhistological techniaue 5th ed. Oxford, New York, Toronto: Oxford University Press, 1980. 139-142, 248-249.
- 22. Burt AD, Mutton A, and Day CP. Diagnosis and 32. Haukeland JW, Konopski Z, Eggesbø HB, von interpretation of steatosis and steatohepatitis. Semin Diagn Pathol, 1998; 15:246-58.
- 23. Marques CM, Motta VF, Torres TS, Aquila M, and Mandarim CA.Beneficial effects of exercise training on insulin resistance and nonalcoholic fatty liver 33. Capanni M, and Calella F, . Prolonged omegadisease in high-fat fed C57BL/6 mice. Braz J MedBiol Res, 2010; 43:467-75.
- 24. Buettner R, Parhofer KG, Woenckhaus M, Wrede CE, Kunz-Schughart LA, Schölmerich J, and Bollheimer LC. Defining high-fat-diet rat models: 34. Chou SC,and Chen KW, . The add-on effects of metabolic and molecular effects of different fat types. J Mol Endocrinol. 2006;36:485-501.
- 25. Wang W, Zhao C, Zhou J, Zhen Z, Wang Y, Shen C.and Simvastatin. ameliorates liver fibrosis via 35. Park SH, Lee SG, Kang SK, and mediating nitric oxide synthase in rats with nonalcoholic steatohepatitis-related liver fibrosis. PLoS One. 2013:8:e76538.
- 26. Xu ZJ, Fan JG, Ding XD, Qiao L,and Wang GL. 36. Zhou GD, Li MR, Zhang J, Pan D , Zhao SX, Yang Characterization of high-fat, diet-induced, nonalcoholic steatohepatitis with fibrosis in rats. Dig Dis Sci. 2010;55:931-940.
- 27. Zhang W, Wang LW, Wang LK, Li X, Zhang H, Luo 37. Takayama F, Nakamoto K, Kawasaki H, and LP, Song JC, and v Gong ZJ. Betaine protects against high-fat-diet-induced liver injury bv inhibition of high-mobility group box 1 and Toll-like 2013;58:3198-3206.
- 28. Cole LK, Jacobs RL, and Vance DE. Tamoxifen induces triacylglycerol accumulation in the mouse liver by activation of fatty acid synthesis. Hepatology. 2010;52(4):1258-65.

- and 30. Patel AA, Torres DM, and Harrison SA. Effect of weight loss on non-alcoholic fatty liver disease. J Clin Gastroenterol. 2009;43:970-4.
 - alcoholic fatty liver disease from pathogenesis to management: An update. Obes Rev. 2010;11:430-45.
 - Volkmann HL, Raschpichler G,and Bjøro K, Metformin in patients with non-alcoholic fatty liver disease: A randomized, controlled trial. Scand J Gastroenterol. 2009;44:853-60.
 - 3polyunsaturated fatty acid supplementation ameliorates hepatic steatosisin patients with nonalcoholic fatty liver disease. Aliment Pharmacol Ther,2006; 23:1143-51.
 - Gynostemmapentaphyllum on nonalcoholic fatty liver disease. Altern Ther HealthMed, 2006; 12:34-9.
 - Chung SH. Acanthopanaxsenticosus reverses fatty liver disease and hyperglycemia in ob/ob mice.Arch Pharm Res, 2006: 29:768-776.
 - JF, Yu J,and Zhao JM. Chitosan ameliorates the severity of steatohepatitis induced by high fat diet in rats. Scand J Gastroenterol, 2008; 43: 1317-7.
 - Mankura M .Beneficial effects of Vitis coignetiae *pulliat* leaves on nonalcoholicsteatohepatitis in a rat model. Acta Med Okayama, 2009; 63:105111.
- receptor 4 expression in rats. Dig Dis Sci. 38. Zheng S, Hoos L, Cook J, Tetzioff G, Davis H, Van Heek M, Hwa J. and Ezetimibe. improves high fat and cholesterol diet-induced nonalcoholicfatty liver disease in mice. Eur J Pharmacol, 2008; 584:118-124.

How to cite this article: Obayuwana et al Histological Effects of Aqueous Extract of Moringa oleifera on the Liver Tissues of Wistar rats fed with High Fat Diet; Int. J of Forensic Med Invest 2016; 2(2)1-6.